Charleston Mobile Veterinary Services

SonoPath FOSTERING THE ART OF VETERINARY MEDICINE™ www.charlestonmobile.net info@charlestonmobile.net 800.403.5408

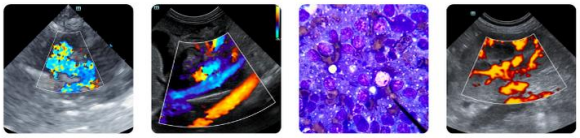

Clinical Sonography & Telecytology

Educational Teleconsultation Services™

PATIENT

Oona Phillips

SPECIES

Feline

BREED

DSH

SEX

Female Spayed

AGE

10 years

WEIGHT

15lbs

INTERPRETED BY

Maggie Machen Lamy, DVM, DACVIM (Cardiology)

IMAGING PERFORMED BY

A. Nicastro, DVM

HOSPITAL NAME

VCA Westbury Animal Hospital

REFERRING VET

Dr. Caughey

INVOICE

47593

DATE

4/16/26

PRESENTING CLINICAL SIGNS

History: CXR showed cardiomegaly. Assess prior to anesthesia.

ECHOCARDIOGRAM FINDINGS

2D, m-mode, color flow and doppler imaging is available. The left ventricular wall is normal in dimension. There is a mildly hyperechoic endocardium consistent with mild fibrosis. The endocardium also appears mildly remodeled. The papillary muscles are normal in size and hyperechoic. The left atrium is normal in size. The right atrium is normal in size. The right ventricle appears normal. The mitral valve is normal in structure and mobility. No obvious valve regurgitation. Blood flow through both the LVOT and RVOT is normal in velocity. No pleural or pericardial effusion seen. No obvious cardiac tumors.

CARDIAC CHART

FELINE CARDIAC PARAMETERS	**BODY WEIGHT** (kg)	**HR** (BPM)	**IVSd** (cm) (Moise, Pipers)	**LVIDd** (cm) (Moise, Pipers)	**LVWd** (cm) (Moise, Pipers)	**FS** (%)	**EF** (%)
NORMAL PARAMETER	------	150-240	0.35-0.55	<2 (mean 1.5)	3.5-0.55	35-67	80-100
PATIENT	6.8	NM	0.50	1.7	0.50	55	90
FELINE CARDIAC PARAMETERS	**LA/AO** (Boon)	**LA/AO HEART BASE (Swe)** (Abbott)	**LA** 2D short axis Base view (cm) (Abbott)		**LVOT VEL** (m/s)	**RVOT VEL** (m/s)	**E max** (m/s)
NORMAL	<1.5	<1.3	<1.2		<1.6	<1.3	<0.9
PATIENT	1.4	1.2	1.2		1.4	1.0	NM

Note: All measurements based upon multi-modal images and methods. An average value is reported.

Adapted from June Boon, Veterinary Echocardiography,1998

Abbott J & MacLean H JVIM 2006;20: 111-119, Moise et al. Am J Vet Res 47:1476, 1986. Pipers et al. Am J Vet Res 40:882, 1979.

INTERPRETATION OF THE FINDINGS & FURTHER RECOMMENDATIONS

Overtly normal cardiac structure and function. The only slight abnormality identified is the LV chamber measures just outside the normal range. That being said, in a 15lb cat, this is considered essentially normal. There is no evidence of elevated left atrial pressure or underlying pathology at this time. There is mild remodeling and fibrosis of the left ventricular wall, which is considered likely a normal age-related finding. Flow through the great vessels is normal, and no significant valve regurgitation is identified.

Given these findings, no medications are indicated. Prognosis is good.

Anesthetic risk is considered mild. Risk for complication with steroid use or fluid administration typically follows LA dilation, which in this case is low. That being said, any cat can experience unexpected signs of intolerance and monitoring of RR/RE is advised particularly in the initiation phase.

PATIENT

Oona Phillips

SPECIES

Feline

BREED

DSH

SEX

Female Spayed

AGE

10 years

WEIGHT

15lbs

INTERPRETED BY

Maggie Machen Lamy, DVM, DACVIM (Cardiology)

IMAGING PERFORMED BY

A. Nicastro, DVM

HOSPITAL NAME

VCA Westbury Animal Hospital

REFERRING VET

Dr. Caughey

INVOICE

47593

DATE

4/16/26

Recommend recheck echocardiogram in 1 year to assess for any progressive issues.

IMAGES

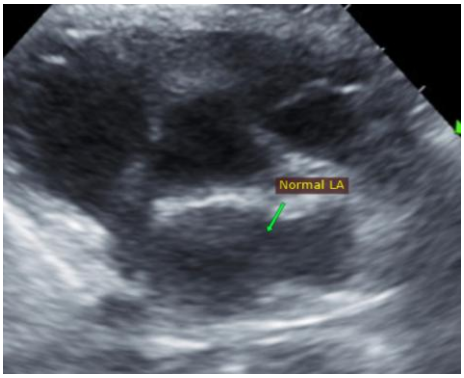

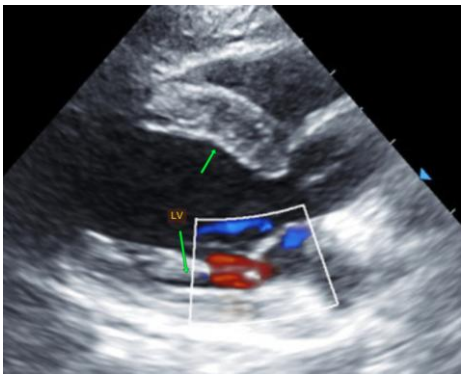

The information and recommendations provided are based on the images presented by the referring veterinarian. No evaluation can be communicated regarding pathology that was not visible in the image/video clips provided.

Thank you for this referral. This report was generated using transcription software, and minor dictation errors may be present. If the clinical or image interpretation does not parallel your findings or if I can be of any further assistance, please contact me.

Maggie Machen Lamy, DVM
Diplomate of the American College of Veterinary Internal Medicine (Cardiology)
info@sonopath.com